CASE REPORT

Fire-eater's pneumonia characterized by pneumatocele formation and spontaneous resolution

Figen Kadakal, Mehmet Atilla Uysal, Nazan Bayram Gülhan, Nurten Güner Turan, Sibel Bayramoğlu, Veysel Yılmaz

ABSTRACT

Liquid hydrocarbons derived from petroleum are widely used in industry and in households. Aspiration of massive amounts may lead to an acute and fatal form of exogenous lipoid pneumonia (fire-eater's pneumonia). We present a rare case of chemical pneumonitis following accidental lamp oil aspiration characterized by pneumatocele formation and spontaneous resolution. Initial findings on posteroanterior chest radio graphs were smoothly circumscribed lower zone masses with and without air-fluid levels. Chest computed tomography also showed multiple thin-walled cavities with and without air-fluid levels. Complete resolution of findings despite initial severe presentation without corticosteroid or antibiotic treatment is noteworthy.

Key words: • pneumonia • computed tomography • radiography

From the Department of Pulmonary Diseases (F.K., M.A.U. *dratilla@yahoo.com*, V.Y.), Yedikule Teaching Hospital for Chest Diseases and Thoracic Surgery, İstanbul, Turkey; the Department of Pulmonary Diseases (N.B.G.), Gaziantep University School of Medicine, Gaziantep, Turkey; and the Department of Radiology (N.G.T., S.B.), Dr. Sadi Konuk Training Hospital, İstanbul, Turkey.

Received 16 December 2007; revision requested 12 May 2008; revision received 22 May 2008; accepted 21 September 2008.

Published online 5 October 2009 DOI 10.4261/1305-3825.DIR.1591-07.1

iquid hydrocarbons derived from petroleum are widely used in industry and in households. Gasoline, fluorochlorocarbon, lubricating oils/motor oils, lighter fluid, mineral spirits, diesel fluid, lamp oil and kerosene are the most frequently encountered liquid hydrocarbon compounds (1). Human beings may be exposed to these compounds by several means, the most common one being accidental aspiration. Petroleum aspiration can also occur in fire-eaters who use a lighter fluid, such as kerosene, for flame blowing. The aspiration of massive amounts of liquid paraffin and petroleum may lead to an acute and fatal form of exogenous lipoid pneumonia (fire-eater's pneumonia) (2). Characteristic clinical symptoms are cough, dyspnea, chest pain and fever. Consolidations, smooth circumscribed nodules, and pneumatoceles are observed on chest radiography (3-5). A steroid and/or antibiotic regimen is the recommended type of treatment (6-8). Our case is a 27-year-old male with chemical pneumonitis following accidental lamp oil aspiration during a flame blowing act. He rejected the treatment regimen and, although he only used analgesics, both clinical and radiological improvements were observed.

Case report

A 27-year-old male patient working as a showman aspirated 50 mL of lamp oil (paraffin mixture) during fire-eating. He was admitted to the emergency service of a local hospital for chills, high fever (40°C axillary), dyspnea and chest pain 4 to 5 hours after the incident. The patient rejected hospitalization and treatment, but later consented to a 2-day course of analgesics. On the third day following the incident, he referred to our outpatient clinic with similar symptoms except fever. Physical examination was normal and his general body habitus was within normal limits. Posteroanterior chest radiograph showed smoothly circumscribed lower zone masses with and without air-fluid levels (Fig. 1). All of the laboratory results were within normal ranges. Pulmonary function test results were as follows: FVC (forced vital capacity), 4.07 L/s (79% predicted); FEV1 (forced expiratory volume in 1 second), 3.83 (L/s) (88% predicted); FEV1/FVC, 94.1%. Chest computed tomography (CT) revealed multiple thin-walled cavities with and without air-fluid levels (Fig. 2). The patient was admitted to the hospital with a diagnosis of chemical pneumonitis. He rejected treatment and thus was discharged with a follow-up appointment in 10 days. During the follow-up examination all his complaints had disappeared and the opacities identified on the initial chest radiograph were also resolving. The patient rejected treatment and was lost to follow-up for 4 months. A control chest CT examination obtained at that time revealed (Fig. 3).

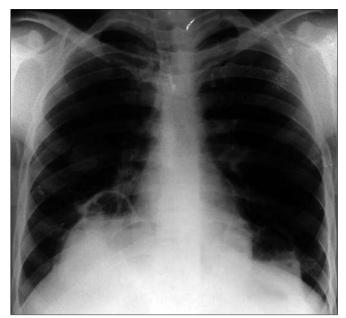

Figure 1. Frontal chest radiograph shows basilar opacities with air-fluid levels.

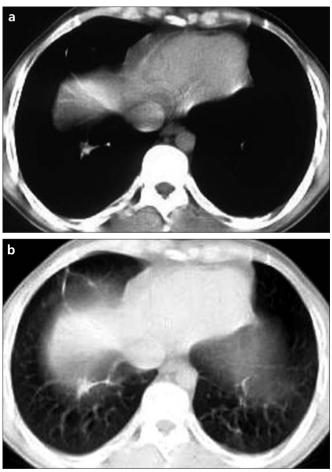

Figure 3. *a*, *b*. Axial chest CT images four months later displayed in the soft tissue (a) and lung (b) windows show complete regression of cystic-cavitary lesions demonstrated in Fig.2.

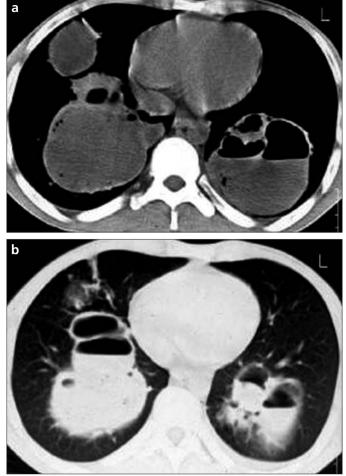

Figure 2. a, **b**. Axial chest CT images on admission displayed in the soft tissue (a) and lung (b) windows show multiple, bilateral basilar cystic lesions containing air-fluid levels and measuring 4–8 cm in diameter.

Discussion

Aspiration of low-volatility and high-viscosity hydrocarbons can lead to pseudotumoral exogenous lipoid pneumonia, which becomes chronic and is often asymptomatic. The most common example is the aspiration of paraffin oil. Aspiration of high-volatility and low-viscosity hydrocarbons can lead to acute pseudoinfectious pneumonia. The most frequently aspirated hydrocarbon is kerosene, but cleaning products including white spirit and petroleum-derived fuels are also reported to be aspirated (9, 10).

Grossi et al. reported necrotising acute bronchiolitis and necrotising acute fibrinous pneumonia as the histological findings in lung tissue obtained one week after ingestion of pyrofluid, according to the features previously reported in experimental models (7, 11). Burkhardt et al. showed inflammatory reactions by electron microscopy in their case report, which is the only study showing that the reaction could be the result of a pseudoinfection (3). The clinical and radiological evolution and laboratory findings of our case support the diagnosis of fire-eater's pneumonia although invasive tissue sampling and thorough microbiologic evaluation are lacking.

Pulmonary manifestations may occur due to any degree of hydrocarbon exposure. Clinical signs are not specific and include fever, cough, dyspnea and gastrointestinal irritation with vomiting (5, 7). Cyanosis, hemoptysis, thoracic pain and/or diarrhea have also been described as symptoms which disappear in 2–3 weeks. Hydrocarbon pneumonia can be fatal in 1–2% of the cases, with cyanosis, apnea and cardiac arrest (12, 13). Diagnosis is straightforward if there is a history of liquid hydrocarbon exposure.

Patients with a history of liquid hydrocarbon aspiration pneumonia may show a range of radiological findings. In a series of exogenous lipoid pneumonia cases due to paraffin oil aspiration reported by Gondouin et al., the most frequent radiological findings were alveolar consolidation (51%), ground-glass opacities (39%), and alveolar nodules (23%) (14).

High resolution CT is the best imaging method for lipoid pneumonia diagnosis. It may demonstrate alveolar consolidations, ground-glass attenuation, interstitial abnormalities including thickening of interlobular septa and intralobular interstitium, and small, ill-defined centrilobular nodules. It also demonstrates possible complications, such as pneumatocele formation and pneumothorax (15, 16).

Imaging findings on chest radiographs usually resolve within 2 weeks to 8 months, leaving only minimal scarring (4, 5). In our case, chest radiograph and CT revealed smoothly circumscribed lower zone masses with air-fluid levels. After one month, the symptoms regressed and there was remarkable radiological recovery. The control screening at the fourth month showed merely sequelae.

Pneumothorax and pneumomediastinum rarely complicate hydrocarbon pneumonia. In a series of 3,462 Iranian children with accidental hydrocarbon poisoning, chest radiographs demonstrated pneumothorax in 6 and pneumomediastinum in 2 of the cases (17). Treatment is usually supportive and may require ventilatory support. The utility of antibiotics and corticosteroids in the treatment is still a matter of debate. Borer and Koelz reported that symptomatic treatment is sufficient and, in case of any complication, addition of antibiotic treatment would be beneficial, whereas in other published literature, antibiotics and steroids were used in routine management (18).

In conclusion, we presented a case of lamp-oil aspiration in a showman whose radiological findings included multiple thin-walled cavities with and without air-fluid levels. Spontaneous resolution of clinical and radiological manifestations is noteworthy.

Acknowledgements

We are indebted to Gamze Kılıçoğlu and Alp Aker for their invaluable assistance in this study.

References

- 1. Lai MW, Klein-Schwartz W, Rodgers GC, et al. Annual Report of the American Association of Poison Control Centers' National Poisoning and Exposure Database. Clinical Toxicology 2006; 44:803–932.
- Brander PE, Taskinen E, Stenius-Aarniala B. Fire eater's lung. Eur Respir J 1992; 5:112– 114.
- Burkhardt O, Merker HJ, Shakibaei M, Lode H. Electron microscopic findings in BAL of a fire-eater after petroleum aspiration. Chest 2003; 124:398–400.
- 4. Franquet T, Gomez-Santos D, Gimenez A, et al. Fire eater's pneumonia: radiographic and CT findings. J Comput Assist Tomogr 2000; 24:448–450.

- Facon D, Coumbaras J, Bigot E, Bahlouli F, et al. Acute hydrocarbon pneumonia after white spirit aspiration: sequential HRCT findings. Eur Radiol 2005; 15:31–33.
- 6. Gentina T, Leblond TI, Birolleau S, et al. Fire eater's lung: seventeen cases and review of the literature. Medicine 2001; 80:291–297.
- 7. Grossi E, Crisanti E, Poletti G, et al. Fireeater's pneumonitis. Monaldi Arch Chest Dis 2006; 65:59–61.
- Karacan O, Yilmaz I , Eyuboglu FO. Fireeater's pneumonia after aspiration of liquid paraffin. Turk J Pediatr 2006; 48:85–88.
- Osterhoudt KC, Burns EM, Shannon M, Henretig FM. Toxicologic emergencies. In: Fleisher GR, Ludwig S, Henretig FM, eds. Textbook of pediatric emergency medicine. Philadelphia: Lippincott, Williams and Wilkins; 2006; 951–952.
- Barone S. Child-resistant packaging. Consumer Product Safety Review. 2002; 6:3. Available at http://www.cpsc.gov/cpscpub/pubs/cpsr_nws23.pdf. Accessed on December 15, 2007.
- 11. Scharf SM, Heimer D, Goldstein J. Pathologic and physiologic effects of aspiration of hydrocarbons in the rat. Am Rev Respir Dis 1981; 124:625–629.
- 12. Haas C, Lebas FX, Le Jeunne C, et al. Pneumopathies caused by inhalation of hydrocarbons: apropos of 3 cases. Ann Med Intern 2000; 151:438–447.
- 13. Franquet T, Gimenez A, Roson N, et al. Aspiration diseases: findings, pitfalls, and differential diagnosis. Radiographics 2000; 20:673–685.
- Gondouin A, Manzoni P, Ranfaing E, et al. Exogenous lipid pneumonia: a retrospective multicentre study of 44 cases in France. Eur Respir J 1996; 9:1463–1469.
- Marchiori E, Zanetti G, Dante L et al. Lipoid pneumonia in adults: findings on high-resolution computed tomography. Radiol Bras 2007; 5:315–319.
- Laurent F, Philippe JC, Vergier B, et al. Exogenous lipoid pneumonia: HRCT, MR, and pathologic findings. Eur Radiol 1999; 9:1190–1196.
- 17. Marandian MH, Youssefian H, Saboury M, et al. Accidental hydrocarbon ingestion in children. Clinical, radiological, biological and pathological findings in 3,462 cases. Ann Pediatr (Paris) 1981; 28:601–609.
- Borer H, Koelz AM. Fire-eater's lung (hydrocarbon pneumonitis). Schweiz Med Wochenschr 1994; 124:362–367.